

The Effects of Stress Exposure on One Day Aged Broiler Chicken: A pathological Study

H.B. Al-Sabaawy^{*}, A.A. Alhially, Enas S. Mostafa and Soadd M. Al-Hamadany

Department of Pathology and Poultry Diseases, Collage of Veterinary Medicine, University of Mosul, Mosul, Iraq. hadeelbasim2006@gmail.com, 0000-0001-8077-0854

Abstract

WIRONMENTAL stresses such as (transportation, stocking density) increase the risk of animals being exposed to infection and injury, affect the efficiency of the immune system, the health status of the animal, and the ability of animals to adapt to these changes. The current study aimed to detected TGF-B and IL-B1 expression associated with microscopic lesions in one day aged broiler chicken. Twenty-eight birds were collected from the Bashiqa district in Mosul city. Results of the current work showed the presences of macro and micro changes, the macro lesions represented by swelling, congestion and hemorrhage spots in different part of the body. In contrast the microscopic exam of the brain, liver and proventriculus were scored into mild ,moderate and sever lesions which represented by disturbances of growth including (Atrophy of glandular stomach and Sloughing of proventriculus folds), disturbance of circulation represented by (edema and congestion), in addition to degeneration and necrosis cases, immunohistochemistry marker represented by TGF-B and IL-B1 were detected in birds as a biomarker proteins for pathological samples. These finding suggest that these proteins are the significant proliferative markers in broilers under stress condition and could be used as a prophesy for diagnosis of different disease.

Keyword: .IL-B1, TGF-B, Histopath lesion, Transport.

Introduction

Consumers prefer raised chickens meats over other type of meats due to its characteristics while, developing of poultry production blindly will produces more recurrent disability like loss of weight, reduction of welfare and metamorphism of meat[1], it's necessary to maximize broilers production to meet the rising request for proteins of animals due to raising human population in global [2], the capacity of broiler chickens to deal with environmental stress difficulties is one of the major factors in poultry production . Stress is the outcome of biological reaction to an inner or exterior stimuli that endangers an organisms normal physiological homeostasis commercial production of poultry is faced with a various of stress factor such as environmental condition, nutritional factors and inner stress factor which reduce reproduction activity and production and affects the healthy condition of birds[3and4].Birds suffering from different environmental stress factor like thermal stress [5] cool stress[6], limited of feed [7], density of stocking and multiple others.

In spite of improvements in housing and management techniques to counteract the impacts of environmental stress, stressors still vigorously affects poultry output (Abo Ghanima et al.). Body performance, health condition and welfare of birds can all be impacted by Thermal stress, (TS), a well -known physical ecological stressor [5]. TS develops when the body's ability to dissipate heat is exceeded by the amount of heat produced by the body [8]. According to [9], HS is a significant environmental component that lowers hens growth performances. Poultry exposed to TS have a variety of physiological disruption like systemic dysregulation of immunological, endocrine problems, alkalosis of respiratory system and electrolyte imbalance [8,10] and these substantially decreased performance of growth and barrier of the digestive system [9]. by decreasing thermoregulation, heat stress can increase poultry mortality rates, another stress. Cold stress (CS) is another significant environmental stressor. When the ambient temperature falls below 18C, cold stress develops [11]. In this cases, the animals may try to warm itself, leading to tissue damage, sever

*Corresponding author: H.B. Al-Sabaawy, E-mail: hadeelbasim2006@gmail.com, Tel.: 07705598182 (Received 08/12/2023, accepted 13/01/2024) DOI: 10.21608/EJVS.2024.254035.1709

^{©2024} National Information and Documentation Center (NIDOC)

cold-related illness, and ultimately death [12] adult birds have the ability to regulate their body generate heat through temperature and metabolism[12]. however, neonatal birds are sensitive to cold temperature and are unable to endure the extreme condition until they develop ripe organs for thermogenesis[13]. restriction of feed has been classify as one of the physiological stress in poultry[14], particularly in young birds due to their rapid growth and metabolic rate[15] feed restriction negative effects in chickens may depended on time, intensity and extent [16]. There is inclusive evidence that limitation of feeding can result in stressful of physiological reaction, red haemoglobin blood counts, level, and concentration of mean cell haemoglobin were all lower in broiler fed on a limited diet after 3 days [17]. Stocking density (SD) is a crucial environmental factor that has been linked to physiological stress in certain kinds of chicken, which has become a major reason for worry [18], SD effects on health condition, performance activity, welfare, trait of carcass and guilty of meat [19]. Immunity is a main aspect of broiler industry due to its relation with production and growth performance .pervious research have recorded that immunity activity is suppressed under thermal stress [20]. Chemokine and cytokine are important immunity marker. These marker proteins imply the regulation of immunity through hematopoietic and facilitated the homeostasis and host defenses mechanism [21]. primarily they comprise TNF, TGF and IL-S, thermal stress-leading to suppression of the poultry immunity which take place through regulation of gene, thermal stress

increases the expression of TLR1, TLR5, TN- α and IL-4[22]. The aims of this study is to punctuate the pathological lesions that affected one day aged broiler chicken

Material and Methods

Ethical approve

The supervision and ethical approval were received from the Ethics Committee for the experimental animal using under the code number UM.VET.2022.075, college of Veterinary Medicine, University of Mosul.

Sample collection

Twenty-eight Cobb birds with one-day aged were randomly collected from the poultry fields of Bashiqa district in Mosul city.

Histopathological analysis

The present study focused on clinical symptoms, posthumous and Histopathological lesion. Twenty-eight of dead birds with one-day-old aged were collected randomly and examined for any abnormal changes. Brain, liver and periventricular of all affected samples were grasped from necropsied chicks, fixed in neutral buffered formalin with 10% con, severed, and stained with routine stain (H&E) for examination under light microscope [23]. After conducting the anatomical and histological characteristics of the affected samples, the pathological lesions were classified according [24], represented by their categories and characteristic of lesion Table (1).

Categories	Lesion characteristic Hyperplasia, Atrophy in neuron cell & Sloughing of Proventriculus folds		
Disturbances of growth			
Disturbances of circulation	Edema & congestion		
Inflammation	Encephalitis & infiltration of inflammatory cell in brain and Proventriculus		
Degeneration	Vacuolar degeneration		
ecrosis Premature death of cell and Loss of hepatocytes architectures			

TABLE 1. Categories and characteristic of lesion

Immunocytochemistry

Tissue section were fixed in a clearing agent (xylene), in a chain of ethanol they were rehydrated and then washed in phosphate buffered saline (BPS). After that, H_2O_2 with 3% concentration was added to repress the activity of endogenous peroxidase for 30 minutes .For 60 minutes at 25 Celsius the section were blocked and incubated overnight at 4 Celsius with the primary antibody .The primary antibodies reaction used were transforming growth factor-beta (TGF-B) rabbit polyclonal (dilution 1:200, Minneapolis, MN,

China)and Interleukin 1 beta(IL-B) mouse monoclonal(dilution 1:50, Clone sc-7966). After washing of the section it incubated for 1 hours at 37 Celsius with poly-HRP Goat Anti–rabbit IgG (dilution 1:50, China) then the section detected with a complex of an avidin-biotin ,stained with H&E for 60 second and by a distal water they washed, dehydrated and covering by slide slipped. The histological sections were seen by electron microscope and photographed with a digital camera[25].

Result

Histopathological finding was observed in brain represented by inflammation, gliosis of cell, oedema and degenerative and necrosis changes (Figure 1 a, b, c), vacuolation and necrosis of hepatocytes, loss of architectures in addition to congestion and Binucleated of hepatic cell were observed in (Figure 2 d, e, f). There were also atrophy of proventriculus glands, hyperplasia in addition to sloughing of the fold were observed in (Fig. 3 g, h, i). as well the stage and score of Histopathological lesions are showed in Table (2).

Grade and score of Histopathological findings						
	Growth disturbances	Circulation disturbances	Inflammation	Degeneration	Necrosis	
Grade	Moderates & Sever	Mild	Mild	Moderates	Sever	
Score	2&3	1	1	2	3	
			0			

TABLE 2. Grade and score of Histopathological lesions

Fig. 1. Micrograph of broiler brain showed necrosis (black arrow) with inflammation (blue arrow),10X A, congestion (black arrow),40X B, hyper atrophy of neuron cell (blue arrow) and vacoulation (black arrow), 40X C .H&E.

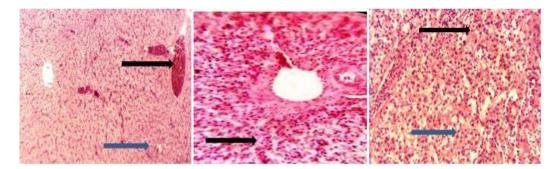

Fig. 2. Micrograph of broiler liver showed Loss of hepatocytes architectures (blue arrow) and congestion (black arrow) 10X A, infiltration of inflammatory cell (blake arrow),10X B, Binucleated hepatocytes (black arrow) in addition to vacoulation (blue arrow)),40X C .H&E.

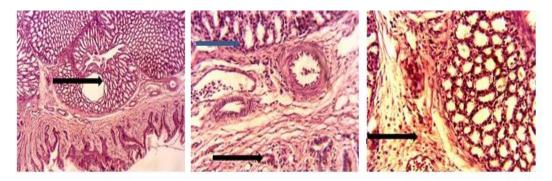

Fig. 3. Micrograph of broiler Proventriculus showed atrophy of gland (black arrow)10X A, atrophy of glands (black arrow) as well infiltration of inflammatory cell (blue arrow), 40X, C, infiltration of giant cell 40 X C. H&E.

IHC Results

Immunocytochemistry scoring analysis of TGF-B and IL-B1 proteins in affected section showed positive staind in the cytoplasma and extracellular. For the both protein markers figure 4(g,h,i) showed sever expression while figure 5 (k,l,m)showed modreats expression for TGF-Band ILB1.

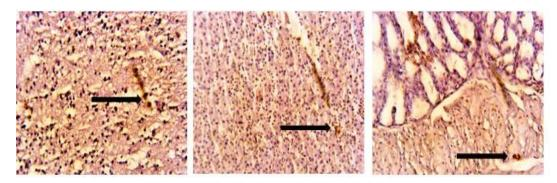

Fig. 4. Cytoplasmic expression of TGF-B in brain (g), (h)liver and Proventriculus (i), IHC,400µm.

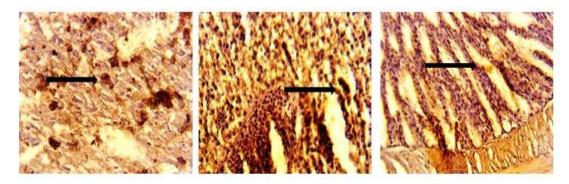

Fig. 5. Extracellular expression of IL-B1 in brain (k), liver (I) and proventriculus (m), IHC,400µm.

Discussion

Stress factors challenges the homeostatic condition of the living organisms. The response to stress includes intricate reaction to maintain invariable state. The Histopathological section of brain, liver and proventriculs showed the presence of degeneration and liguifactive necrosis of cells. The earliest reaction that can be seen before the occurrence of necrosis at the organs and tissue is a cell degeneration, degeneration and necrosis occurs due to insufficiency of oxygen (O₂) caused the failure of adenosine triphosphate (ATP)synthesis leading to sodium (Na⁺) and potassium (K⁺) pumps failure and loss control of cell volume [26]. Degeneration of cell is also known as vacuolar or hydropic degeneration and also called swelling of cell .Due to overabundance of water ,the volume and size of cell increased leading to failure of it to maintain proper homeostasis. Usually degeneration of cell involve cellular membranes damage, deficiency in the production of cellular energy or enzymes injury regulation of ion channels membranes [27]. According to [28], when stress factors such as heat, overcrowding and transport occurs on chicken it will finally reduce the intake of oxygen and these associated with hypothalamic

hypoxia, pathways of oxygen and abnormalities in the tissue of lung .Environmental pollutants like ammonia(NH₃),copper(Cu), hydrogen sulfide (H₂S) and Arsenic (As) can causes oxidative stress when gulped by birds[29]theses pollutants material causing inhibition in the activity of antioxidant enzyme like, SOD,GPX and CAT, inducing oxidative stress through increasing levels of MDA and H₂O₂ which results in inflammatory reaction injury and infiltration of inflammatory cell mediated by signalling pathway[30]enhancing the production of reactive oxygen species (ROS) that impairing and damage the respiratory and immune system in broiler [31 & 32]. There were generalized oedema and congestion in the liver and brain. Environmental stress factors challenge the live organism homeostatic state, Binucleated of hepatocytes occurs as results of cell injury. After that regeneration. Therefore, in order to maintain a steady state, the stress response involves. increase rate of heart and increased blood flow to liver and brain [34] brain and Proventriculus Histopathological features showed the presence of atrophy ,hyperplasia and sloughing of epithelial cell and these belong to present of irritation causes, inflammatory factor ,bacterial ,parasitic and even infection [26]. The more powerful fungal

fibrogenic cytokine involved in the causes of fibrotic diseases is TGF-B, these markers transmit signals via its trans membrane receptors of serine, threonine(Type 1 and 2 receptors). These receptors -regulated Smad2 and Smad3 are then phosphorylated and translocate into the nucleus where they bind to DNA and control the transcription of inflammation gene [34].Heat shock protein are a type of proteins that produced from a cell in responses to different type of stress factor ,TGF-B and IL-B1 can regulate HSP70 and HSP 90 expression these refers to the role of these cytokines in regulatory of body immunity .Heat shock proteins is later known to stimulate the production of other types of inflammatory cytokines or proinflammatory cytokine [35].

Conclusion

Ecological stress like transport and density has a negative impacts health broilers performance and these can causes increasing in secretion of stress hormone which adversely affects performance growth and leading to mortality effective conducted techniques are key to increasing healthy condition and profit boosting to enhance chickens adaptive under stress, proteins marker expression (IL-B and TGF-B) increasing during stress circumstances.

Authors contributions

All authors participated equally in preparing this work.

Interest Conflict

No conflict of interest about this work

Acknowledgment

The authors thankfulness and appreciate the college of Veterinary Medicine at University of Mosul.

References

- Arikan, M. S., Akin, A. C., Akcay, A., Aral, Y., Sariozkan, S., Cevrimli, M. B. and Polat, M. Effects of transportation distance, slaughter age, and seasonal factors on total losses in broiler chickens. *Brazilian Journal of Poultry Science*, **19**, 421-428 (2017). https://doi.org/10.1590/1806-9061-2016-0429
- Gou, Z., Abouelezz, K. F. M., Fan, Q., Li, L., Lin, X., Wang, Y. and Ma, X. Physiological effects of transport duration on stress biomarkers and meat quality of medium-growing Yellow broiler chickens. *Animal*, **15**(2), 100079(2021). https://doi.org/10.1016/j.animal.2020.100079
- Elitok, B. and Bingüler, N. Importance of stress factors in poultry. *Juniper Online J. Case Stud.*, 7, 20-22 (2018). https://doi.org/10.19080/JOJCS.2018.07.555723
- 4. Surai, P. F. and Fisinin, V. I. Vitagenes in poultry production: Part 3. Vitagene concept development. *World's Poultry Science Journal*, **72**(4), 793-804

(2016). https://doi.org/10.1017/S0043933916000751

 Tsiouris, V., Georgopoulou, I., Batzios, C., Pappaioannou, N., Ducatelle, R. and Fortomaris, P. Heat stress as a predisposing factor for necrotic enteritis in broiler chicks. *Avian Pathology*, 47(6), 616-624(2018).

https://doi.org/10.1080/03079457.2018.1524574

- Zhang, Z. W., Lv, Z. H., Li, J. L., Li, S., Xu, S. W. and Wang, X. L. Effects of cold stress on nitric oxide in duodenum of chicks. *Poultry Science*, **90**(7), 1555-1561(2011). https://doi.org/10.3382/ps.2010-01333
- Janczak, A. M., Torjesen, P., Palme, R. and Bakken, M. Effects of stress in hens on the behaviour of their offspring. *Applied Animal Behaviour Science*, **107**(1-2), 66-77(2007). https://doi.org/10.1016/j.applanim.2006.09.016
- Lara, L. J. and Rostagno, M. H. Impact of heat stress on poultry production. *Animals*, 3(2), 356-369 (2013). https://doi.org/10.3390/ani3020356
- Goo, D., Kim, J. H., Park, G. H., Delos Reyes, J. B. and Kil, D. Y. Effect of heat stress and stocking density on growth performance, breast meat quality, and intestinal barrier function in broiler chickens. *Animals*, 9(3),107 (2019). https://doi.org/10.3390/ani9030107
- Zhao, F. Q., Zhang, Z. W., Qu, J. P., Yao, H. D., Li, M., Li, S. and Xu, S. W. Cold stress induces antioxidants and Hsps in chicken immune organs. *Cell Stress and Chaperones*, **19**, 635-648 (2014). https://doi.org/10.1007/s12192-013-0489-9
- Mozo, J., Emre, Y., Bouillaud, F., Ricquier, D. and Criscuolo, F. Thermoregulation: what role for UCPs in mammals and birds?. *Bioscience Reports*, 25(3-4), 227-249 (2005). https://doi.org/10.1007/s10540-005-2887-4
- Mujahid, A. Acute cold-induced thermogenesis in neonatal chicks (Gallus gallus). Comparative Biochemistry and Physiology Part A: Molecular & Integrative Physiology, 156(1), 34-41(2010). https://doi.org/10.1016/j.cbpa.2009.12.004
- Najafi, P., Zulkifli, I., Soleimani, A. F. and Kashiani, P. The effect of different degrees of feed restriction on heat shock protein 70, acute phase proteins, and other blood parameters in female broiler breeders. *Poultry Science*, 94(10), 2322-2329 (2015). https://doi.org/10.3382/ps/pev246
- Mench, J. A. Broiler breeders: feed restriction and welfare. World's Poultry Science Journal, 58(1), 23-29 (2002). https://doi.org/10.1079/WPS20020004
- Trocino, A., White, P., Bordignon, F., Ferrante, V., Bertotto, D., Birolo, M. and Xiccato, G. Effect of feed restriction on the behaviour and welfare of broiler chickens. *Animals*, **10**(5), 830 (2020). https://doi.org/10.3390/ani10050830

- 16. Bratte, L. Influence of early skip-a-day feed withdrawal on the haematological indices, serum protein and nutrient digestibility of broilers. *Pakistan Journal of Nutrition*, **10**(9), 831-835(2011). https://doi.org/10.3923/pjn.2011.831.835
- Li, X. M., Zhang, M. H., Liu, S. M., Feng, J. H., Ma, D. D., Liu, Q. X. and Xing, S. Effects of stocking density on growth performance, growth regulatory factors, and endocrine hormones in broilers under appropriate environments. *Poultry Science*, 98(12), 6611-6617(2019). https://doi.org/10.3382/ps/pez505
- Bilal, R. M., Hassan, F. U., Farag, M. R., Nasir, T. A., Ragni, M., Mahgoub, H. A. and Alagawany, M. Thermal stress and high stocking densities in poultry farms: Potential effects and mitigation strategies. *Journal of Thermal Biology*, 99, 102944(2021). https://doi.org/10.1016/j.jtherbio.2021.102944
- Petek, M., ÜSTÜNER, H. and YEŞİLBAĞ, D. Effects of stocking density and litter type on litter quality and growth performance of broiler chicken. *Kafkas Üniversitesi Veteriner Fakültesi Dergisi*, 20(5),1-7 (2014). https://doi.org/10.9775/kvfd.2014.11016
- 20. El-Kassas, S., Abdo, S. E., El-Naggar, K., Abdo, W., Kirrella, A. A. and Nashar, T. O. Ameliorative effect of dietary supplementation of copper oxide nanoparticles on inflammatory and immune reponses in commercial broiler under normal and heat-stress housing conditions. *Journal of Thermal Biology*, 78, 235-246(2018).

https://doi.org/10.1016/j.jtherbio.2018.10.009

- Kaiser, P., Wu, Z., Rothwell, L., Fife, M., Gibson, M., Poh, T. Y. and Shini, S. Prospects for understanding immune-endocrine interactions in the chicken. *General and Comparative Endocrinology*, **163**(1-2), 83-91 (2009). https://doi.org/10.1016/j.ygcen.2008.09.013
- 22. He, S., Yu, Q., He, Y., Hu, R., Xia, S. and He, J. Dietary resveratrol supplementation inhibits heat stress-induced high-activated innate immunity and inflammatory response in spleen of yellow-feather broilers. *Poultry Science*, **98**(12), 6378-6387(2019). https://doi.org/10.3382/ps/pez471
- Al-Sabaawy, H. B., Rahawi, A. M. and Al-Mahmood, S. S. Standard techniques for formalin-fixed paraffinembedded tissue: A Pathologist's perspective. *Iraqi J. Vet. Sci.*, **35**(1), 127-135 (2021). https://doi.org/10.33899/ijvs.2021.131918.2023
- 24. Al-Taee, S. K. and Alhamdani, A. H. Quantification histopathological analysis in the gills of carp fish exposed to sub lethal concentration of nano zinc oxide. *Iraqi Journal of Veterinary Sciences*, **36**, 61-68(2022). http://dxi.org/10.22800/film.2022.1252(5.2471)

http://doi.org/10.33899/ijvs.2022.135365.2471

25. Al-Jameel, W. H., Al-Sabaawy, H. B., Abed, F. M. and Al-Mahmood, S. S. Immunohistochemical

expression of proliferation markers in canine osteosarcoma. *Iraqi Journal of Veterinary Sciences*, **36**(4), 1097-1102 (2022). http://doi.org/ 10.33899/ijvs.2022.133138.2177

- McGavin, M. D. and Zachary, J. F. *Pathologic basis* of veterinary disease. Elsevier Health Sciences (2006). ISBN-13:978-0-323-02870-7
- Akinyemi, F. and Adewole, D. Environmental stress in chickens and the potential effectiveness of dietary vitamin supplementation. *Frontiers in Animal Science*, 2, 775311 (2021). https://doi.org/10.3389/fanim.2021.775311
- 28. Teyssier, J. R., Brugaletta, G., Sirri, F., Dridi, S. and Rochell, S. J. A review of heat stress in chickens. Part II: Insights into protein and energy utilization and feeding. *Frontiers in Physiology*, 1521(2022). https://doi.org /10.3389/fphys.2022.943612
- 29. Xing, H., Peng, M., Li, Z., Chen, J., Zhang, H. and Teng, X. Ammonia inhalation-mediated mir-202-5p leads to cardiac autophagy through PTEN/AKT/mTOR pathway. *Chemosphere*, 235, 858-866(2019). https://doi.org/10.1016/j.chemosphere.2019.06.235
- 30. Chen, M., Li, X., Shi, Q., Zhang, Z. and Xu, S. Hydrogen sulfide exposure triggers chicken trachea inflammatory injury through oxidative stressmediated FOS/IL8 signaling. *Journal of Hazardous Materials*, 368, 243-254(2019). https://doi.org/10.1016/j.jhazmat.2019.01.054
- 31. Sawyer, D. B., Siwik, D. A., Xiao, L., Pimentel, D. R., Singh, K. and Colucci, W. S. Role of oxidative stress in myocardial hypertrophy and failure. *Journal* of Molecular and Cellular Cardiology, 34(4), 379-388(2002). https://doi.org/10.1006/jmcc.2002.1526
- Song, B., Tang, D., Yan, S., Fan, H., Li, G., Shahid, M. S. and Guo, Y. Effects of age on immune function in broiler chickens. *Journal of Animal Science and Biotechnology*, **12**, 1-12 (2021). https://doi.org/10.1186/s40104-021-00559-1
- 33. Nawaz, A. H., Lin, S., Wang, F., Zheng, J., Sun, J., Zhang, W. and Zhang, L. Investigating the heat tolerance and production performance in local chicken breed having normal and dwarf size. *Animal*, **17**(3), 100707 (2023). https://doi.org/10.1016/j.animal.2023.100707
- Leask, A. and Abraham, D. J.TGF-β signaling and the fibrotic response. *The FASEB Journal*, 18(7), 816-827(2004). https://doi.org/10.1096/fj.03-1273rev
- 35. Kobayashi, K., Matsushima-Nishiwaki, R., Yamada, N., Migita, S., Hioki, T., Mizutani, D. and Kozawa, O. Heat shock protein 70 positively regulates transforming growth factor-α-induced hepatocellular carcinoma cell migration via the AKT signaling pathway. *Heliyon*, 6(9), e05002 (2020). https://doi.org/10.1016/j.heliyon.2020.e05002

تاثير التعرض للاجهاد على دجاج التسمين بعمر يوم واحد: دراسة مرضية

هديل باسم السبعاوي ، أيمن الحيالى ، ايناس مصطفى و سؤدد الحمداني

قسم الباثولوجي وأمراض الدواجن-كلية الطب - البيطري- جامعة الموصل - الموصل- العراق.

الخلاصة

الضغوط البيئة مثل (النقل والكثافة)تزيد من خطر تعرض الحيوانات للعدوى والاصابة ,وتؤثر على كفاءة الجهاز المناعي ,الحالة الصحية للحيوان وعلى قدرة الحيوانات للتكيف مع هذه التغيرات .تهدف الدراسة الحالية الى تحديد التعبير البروتيني لل TGF-B وTGF-B وعلاقاتها بالأفات النسيجية المرضية بدجاج التسمين وبعمر يوم واحد ,تم جمع ثمانية وعشرين حالة مصابة من منطقة بعشيقة بمدينة الموصل ,واظهرت النتائج وجود التغيرات العينية والمجهرية تمثلت التغيرات العينية بالانتفاخ والاحتقان مع وجود بقع دموية في اماكن مختلفة من الجسم وبالمقابل كانت الأفات النسيجية للدماغ ,الكبد والمعدة الخديقة مصنفة الى خفيفة ,متوسطة وشديدة للتعبير البروتيني وتمثلت الأفات النسيجية المو(ضمور المعدة الخدية وانسلا خات المعدة الحقيقة)و اضطرابات الدوران (الوذمة والاحتقان)بالإضافة الى التنكس والنخر ,بروتينات الكيماء المناعية النسيجية لل BTGF-8 اعطت اشارات موجبة للأفات المرحية الطيور .تشير هذه النتائج الى ان هذه البروتينات هي علامات تكاثرية مهمة في دجاج التسمين تحت ظروف الاجهاد ويمكن استخدامها كالمنبئ لتشخيص امراض مختلفة م

الكلمات المفتاحية: IL-B1, TGF-B, التغيرات المرضية ، النقل.